

Replacement Sheet

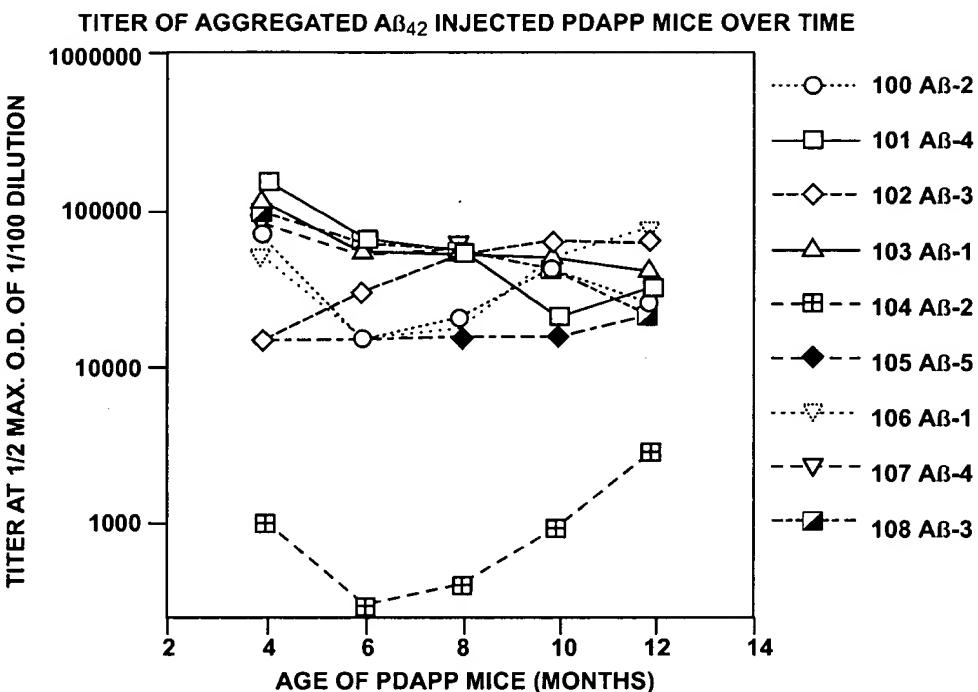

FIG. 1

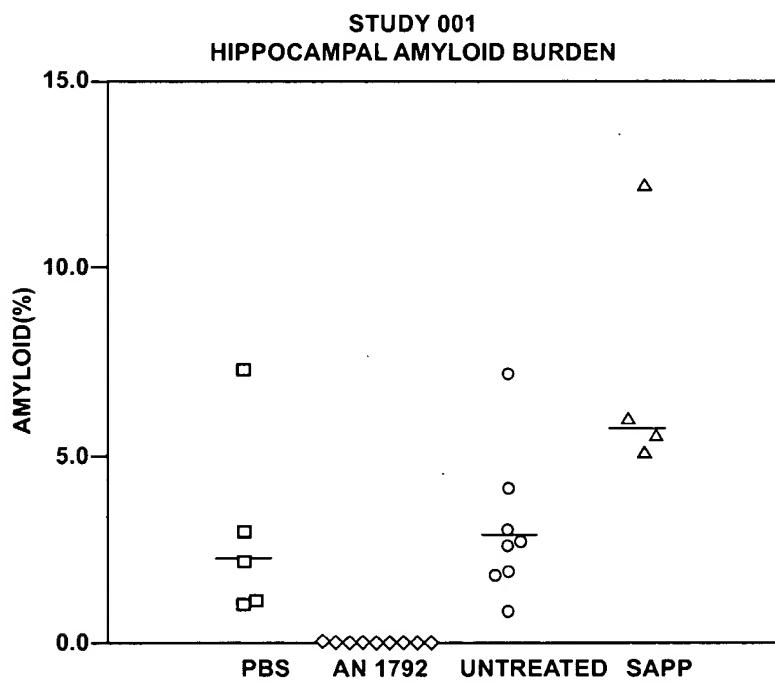

FIG. 2

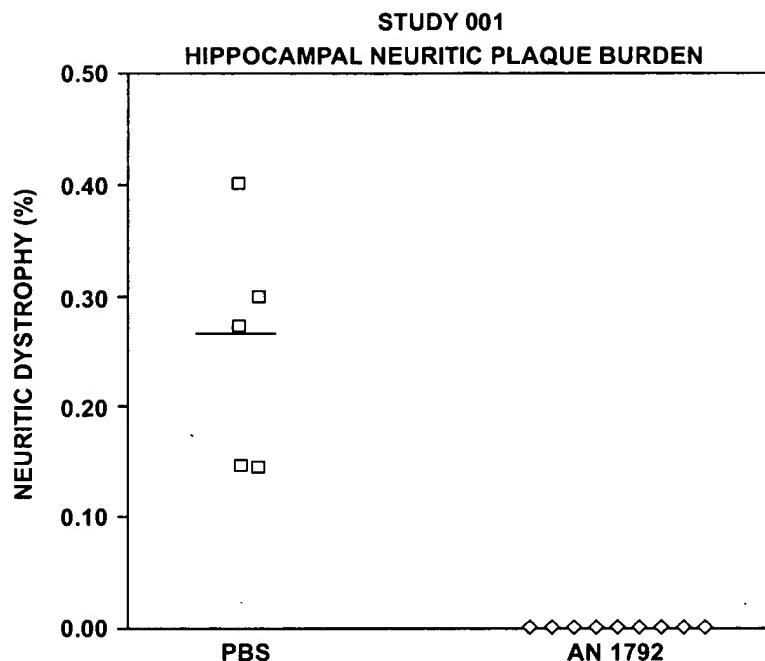

FIG. 3

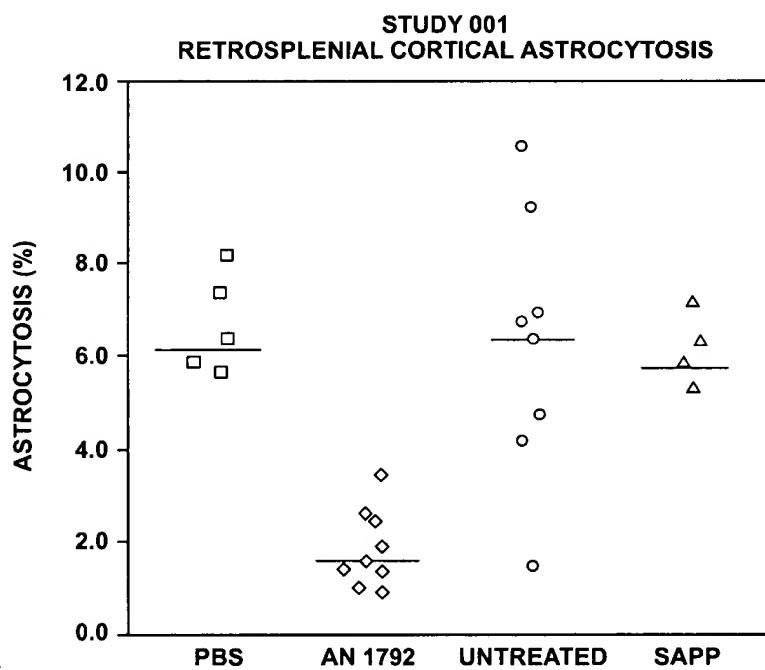

FIG. 4

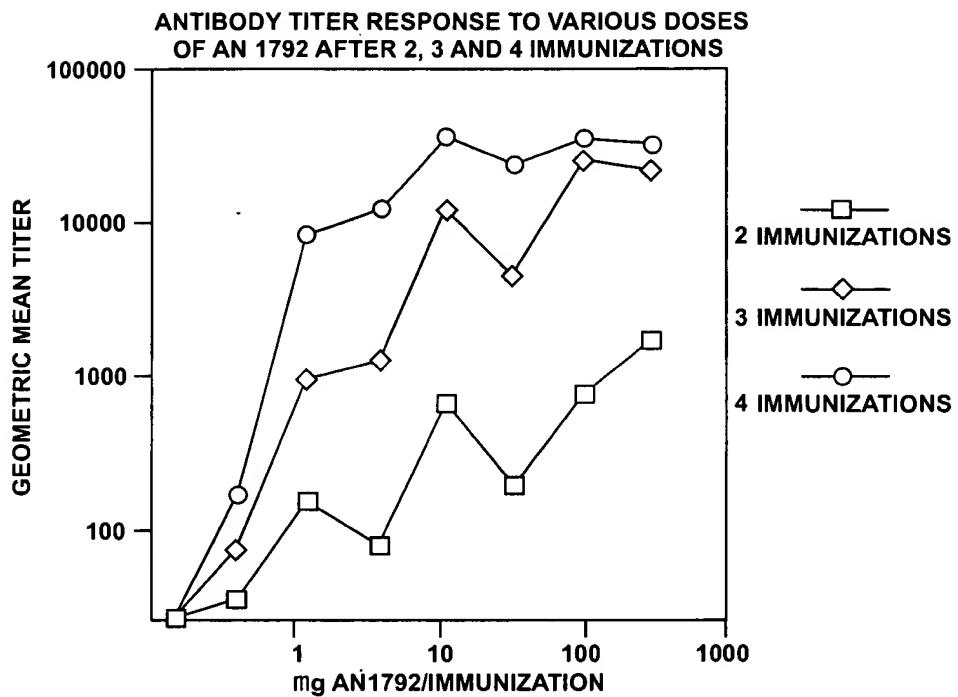

FIG. 5

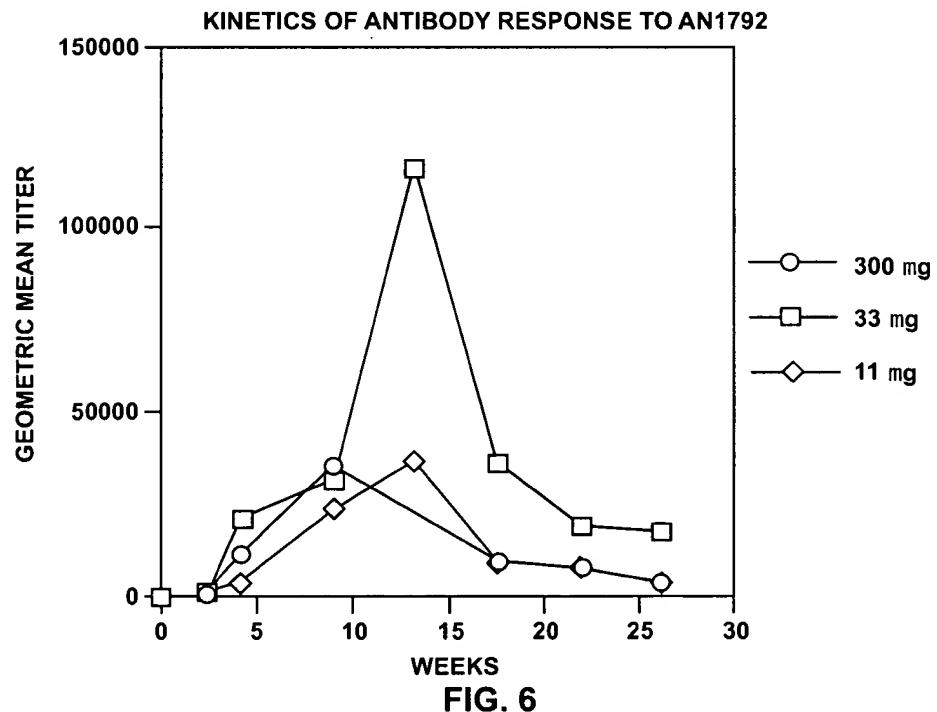

FIG. 6

Replacement Sheet

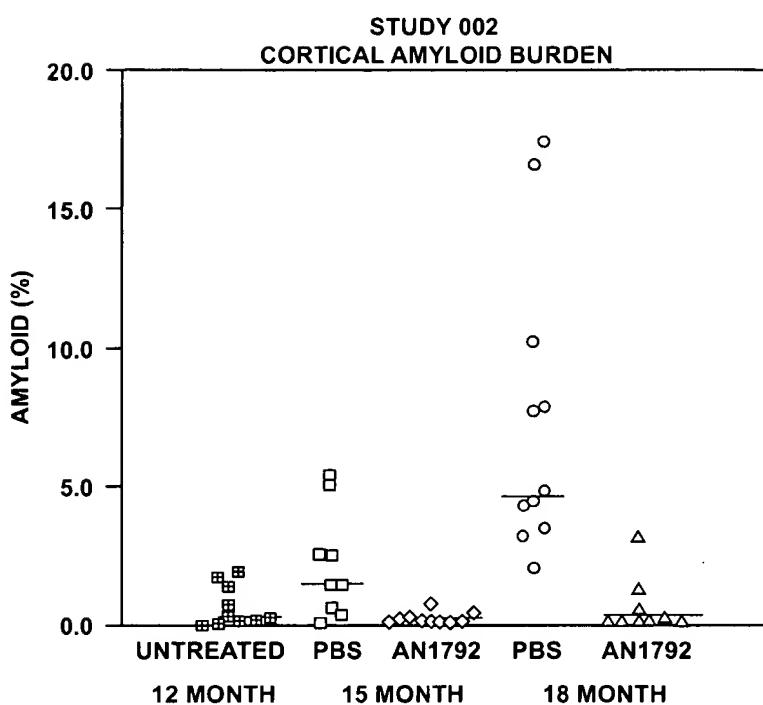

FIG. 7

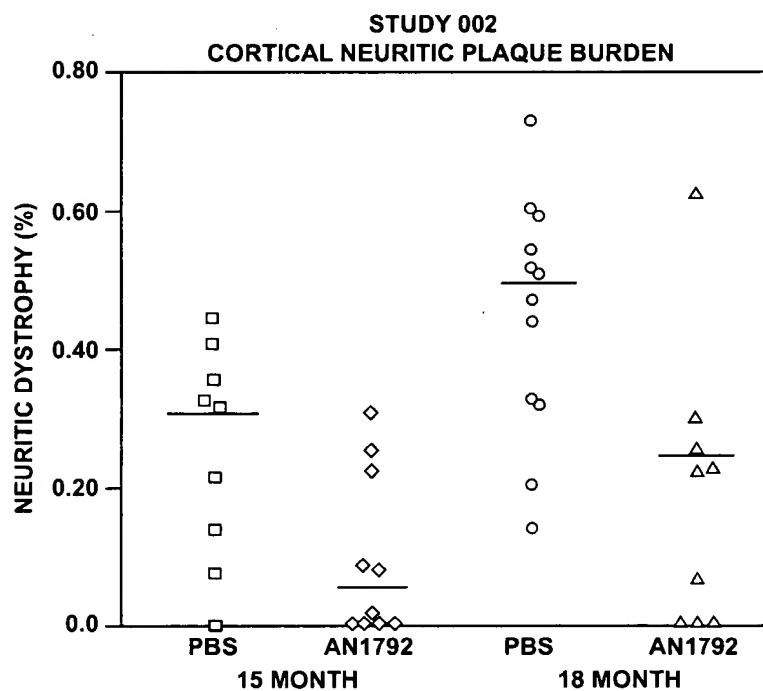

FIG. 8

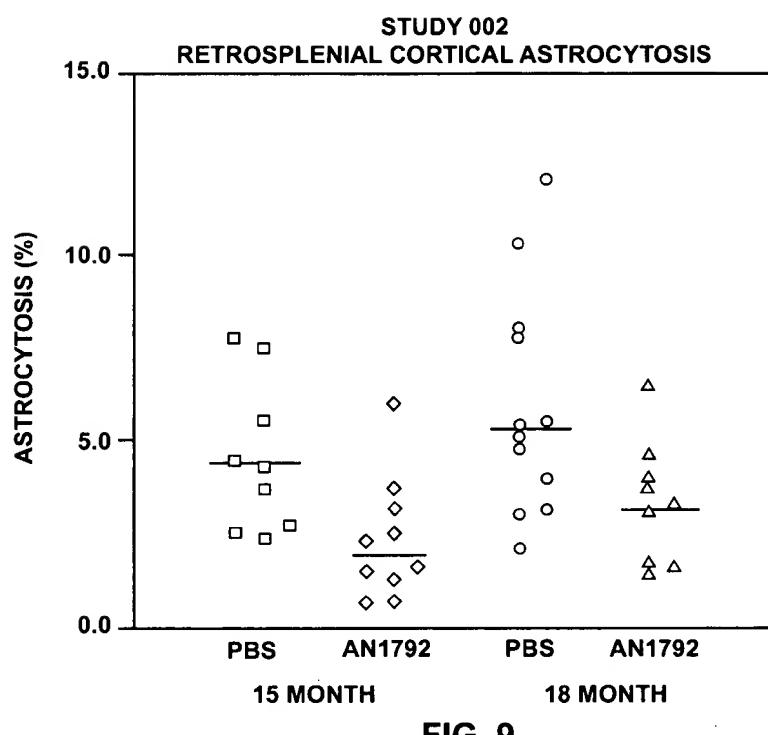

**FIG. 9**



STUDY 002
RETROSPLENIAL CORTICAL ASTROCYTOSIS

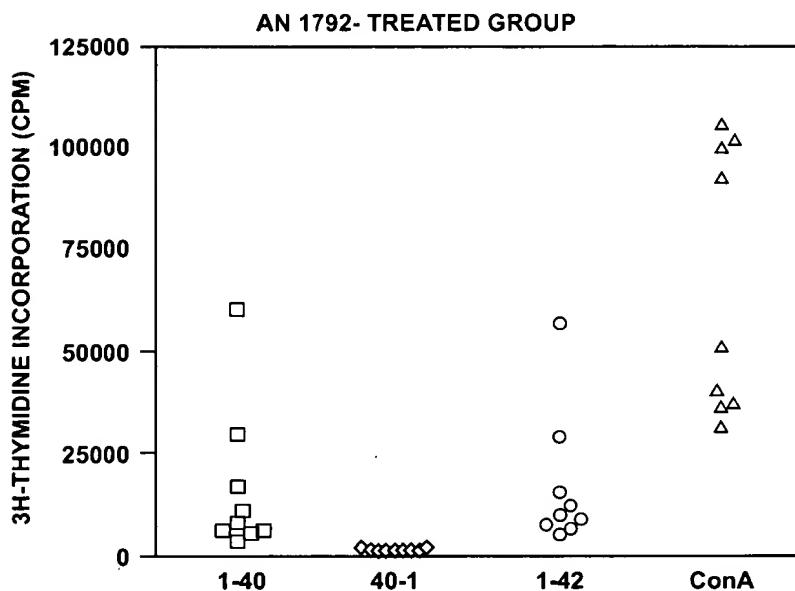

FIG. 10A

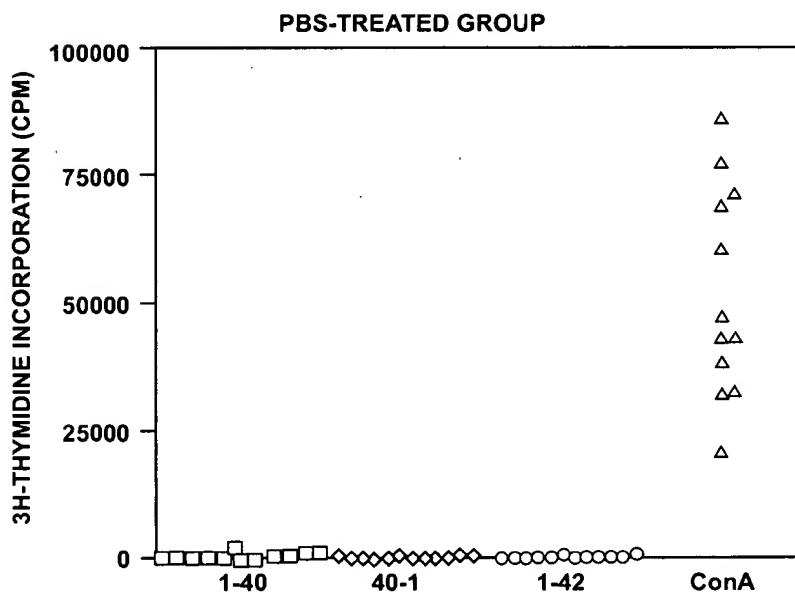

FIG. 10B

Replacement Sheet



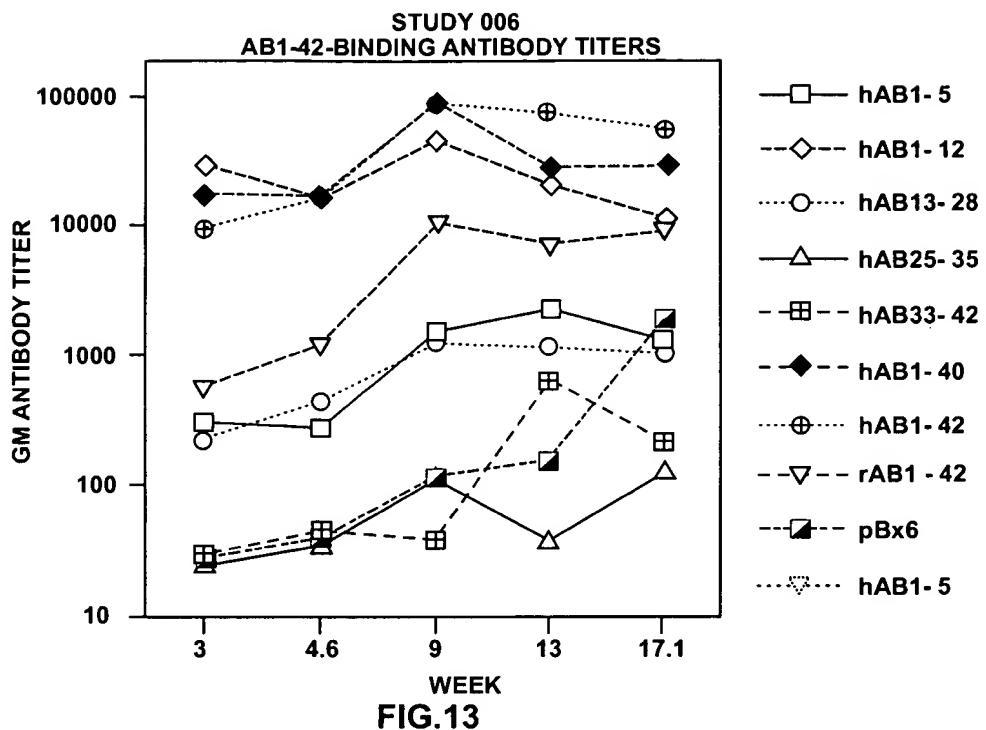

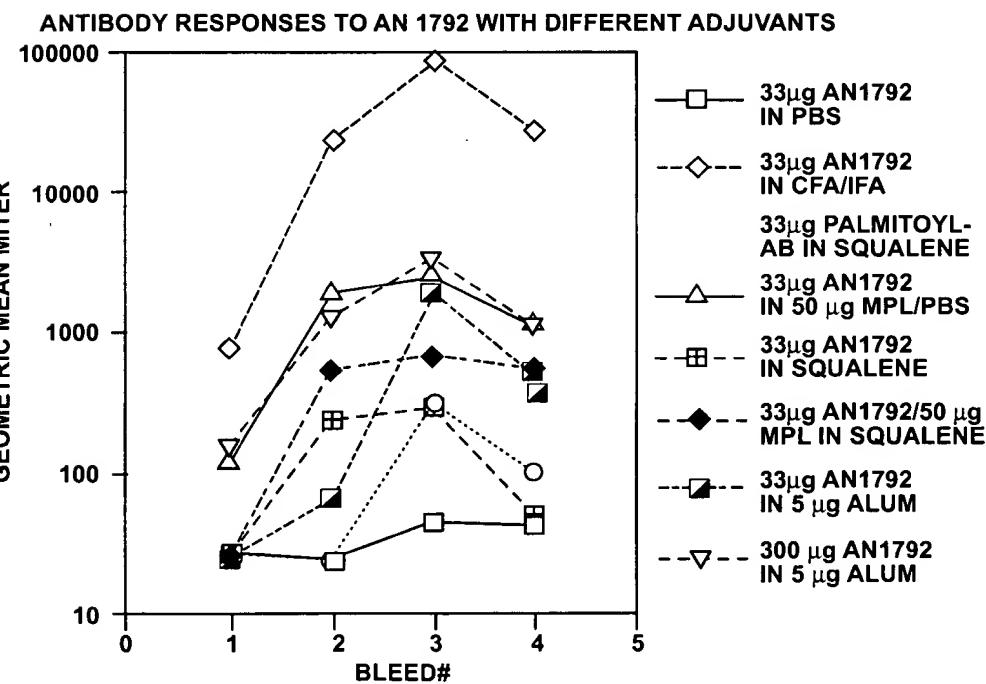

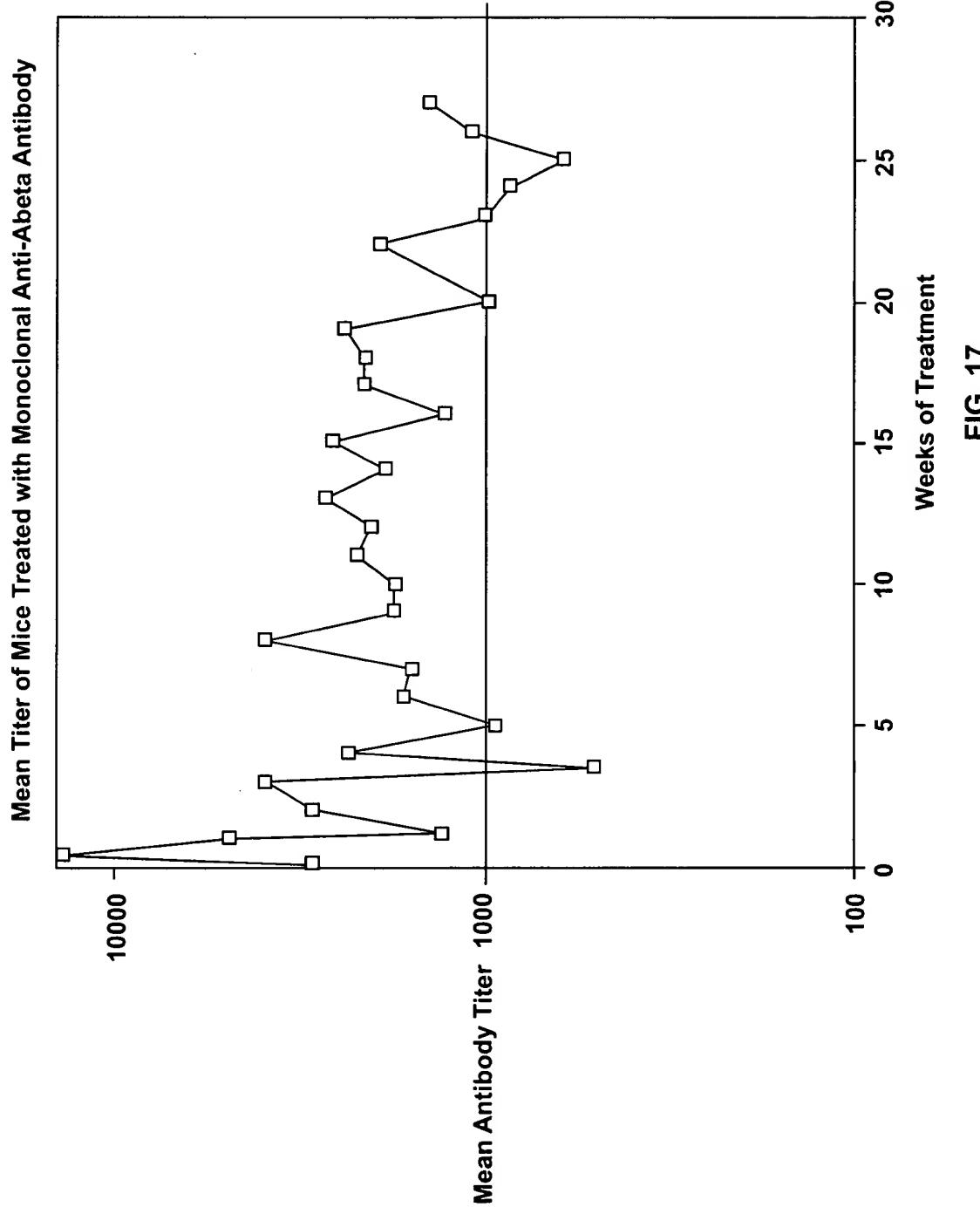

FIG. 17



Mean Titer of Mice Treated with Monoclonal
21F12 Anti-Abeta Antibody

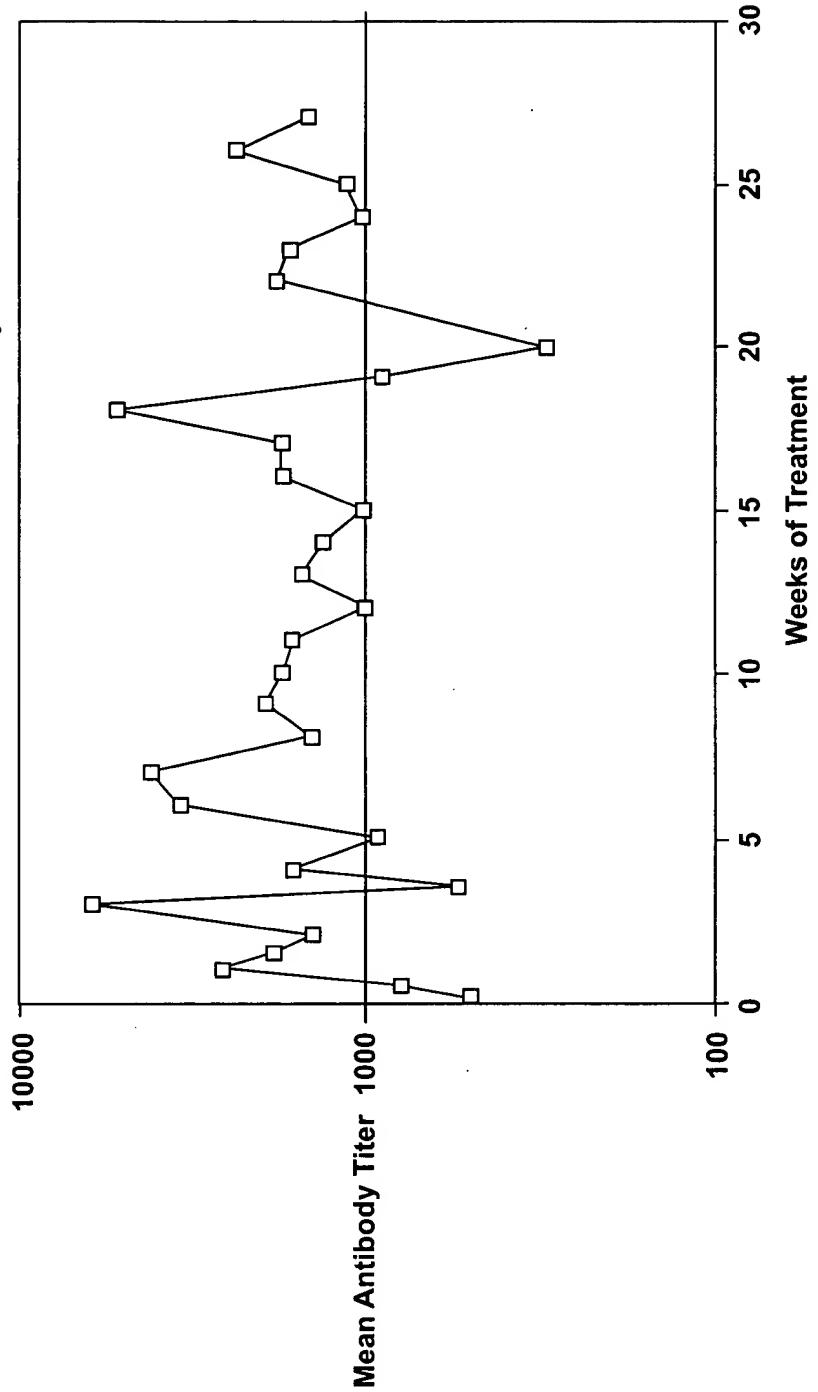

FIG. 18



Replacement Sheet

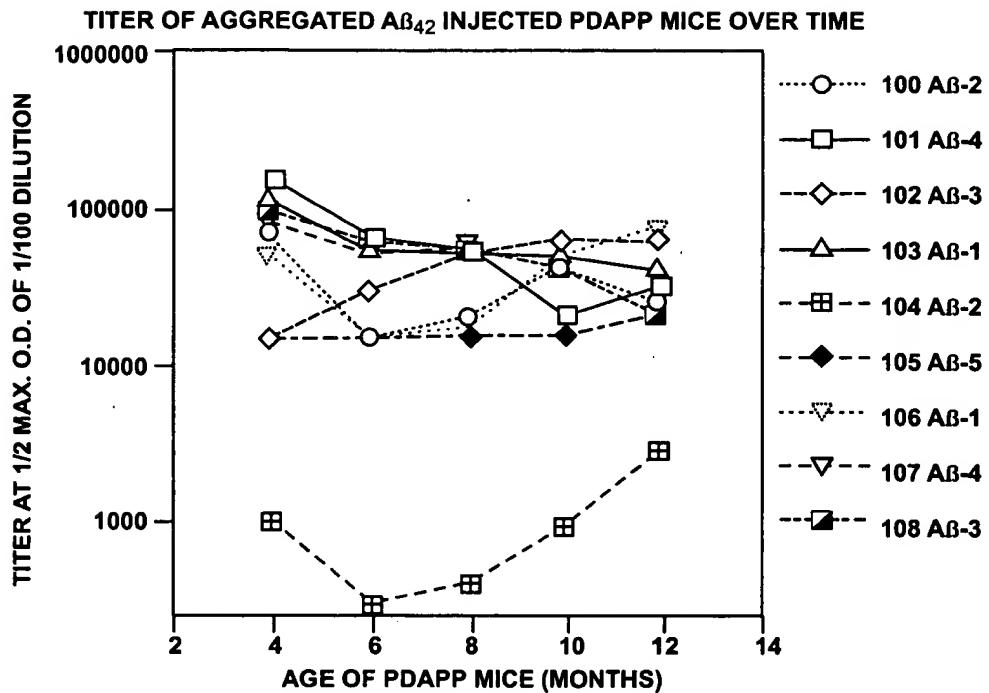

FIG. 1

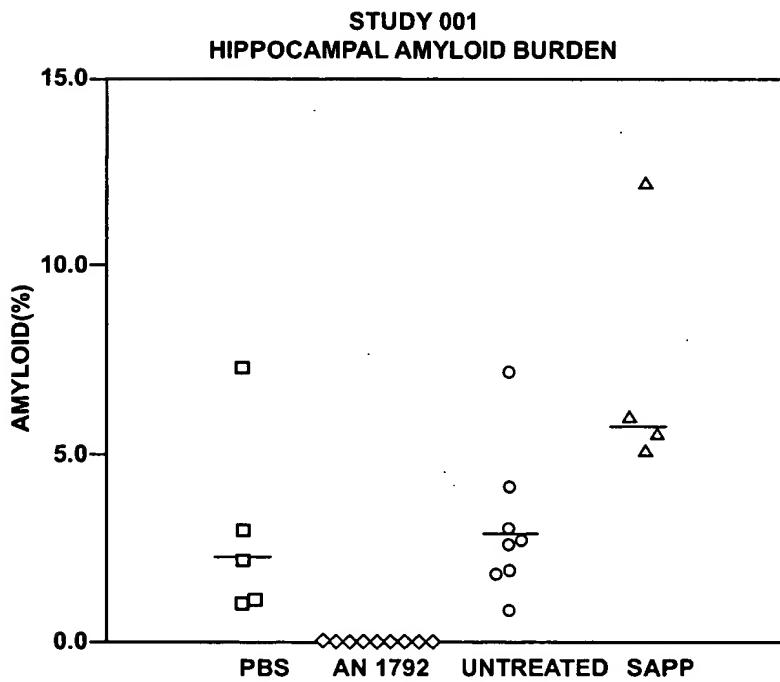

FIG. 2

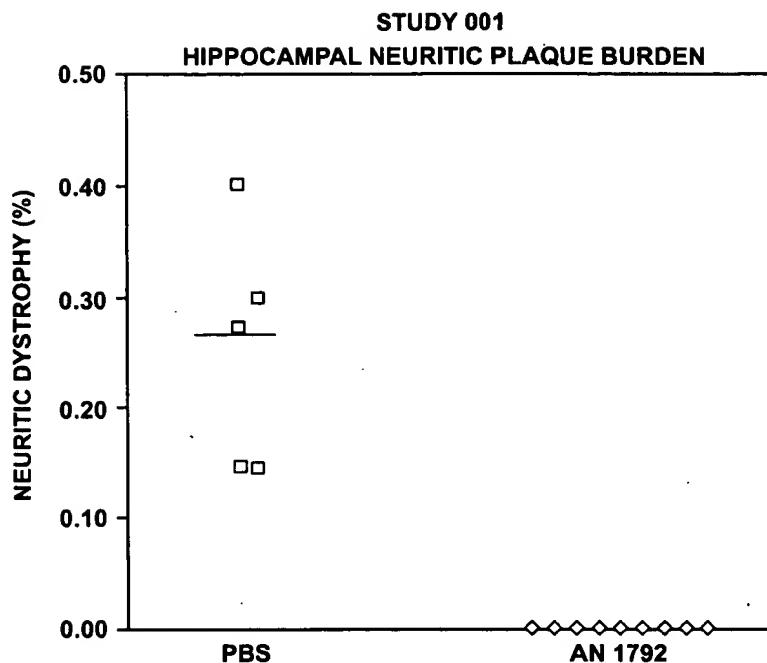

FIG. 3

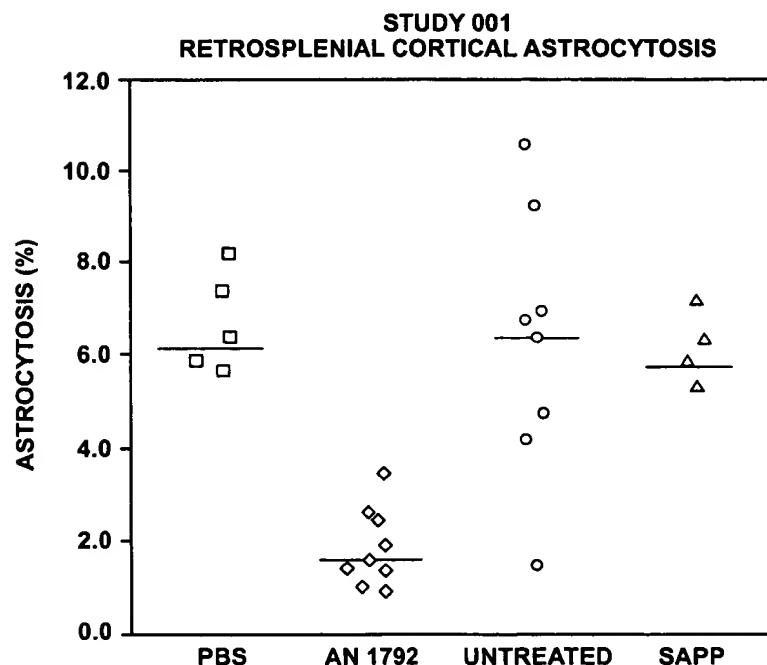

FIG. 4

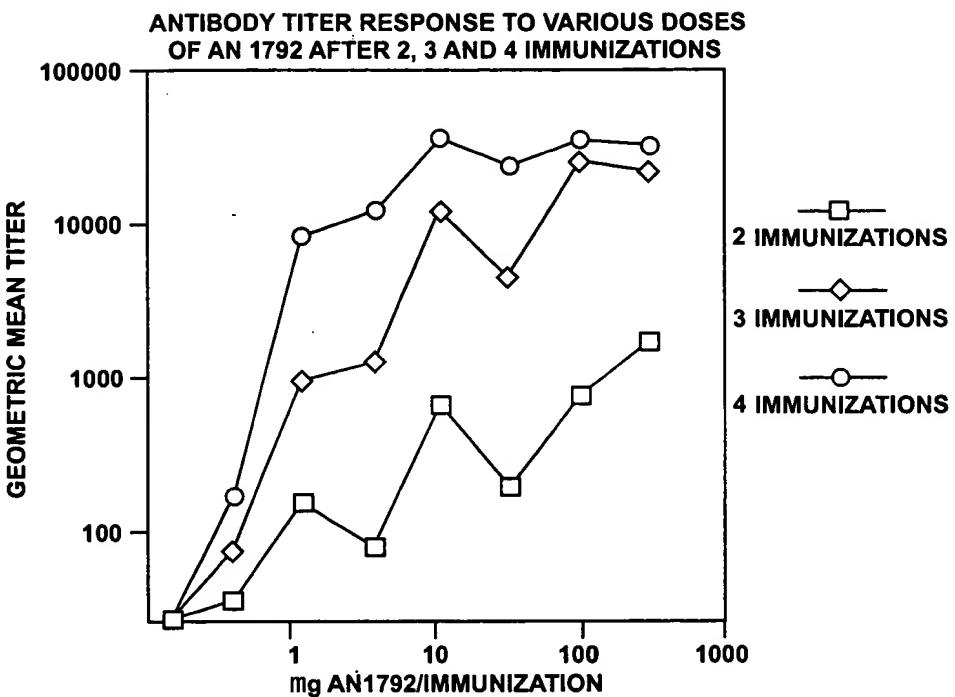

FIG. 5

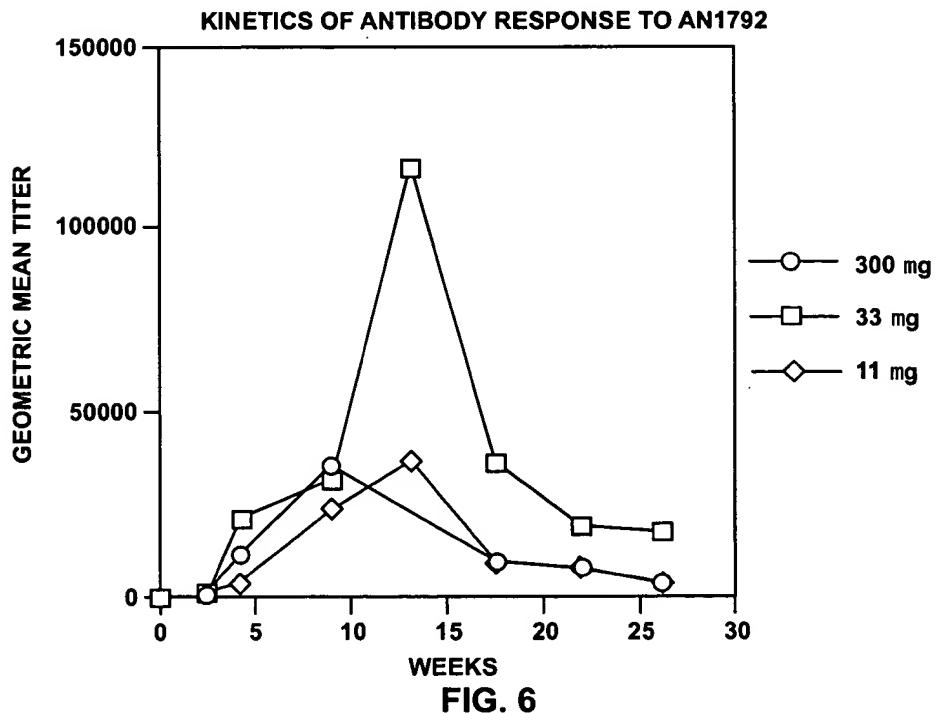

FIG. 6

Replacement Sheet

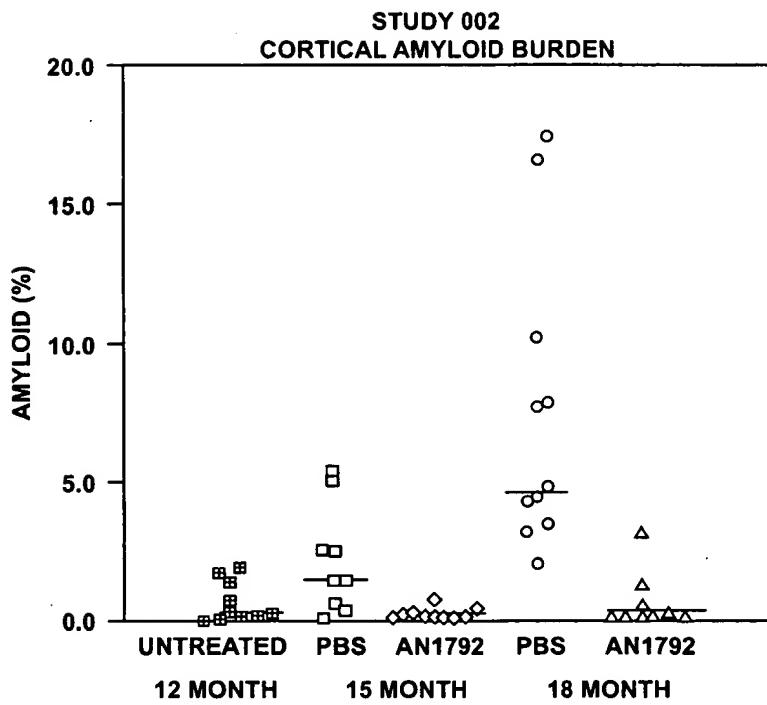

FIG. 7

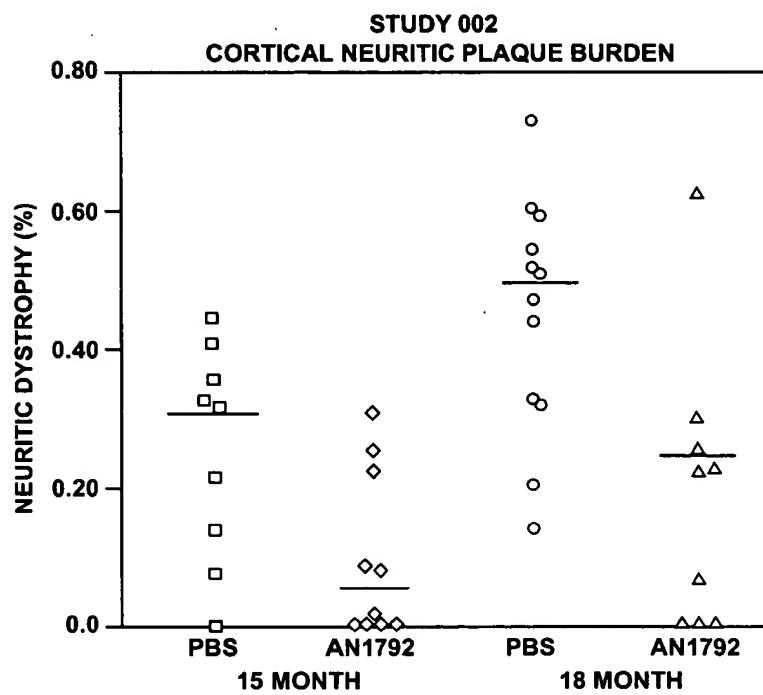

FIG. 8



Replacement Sheet

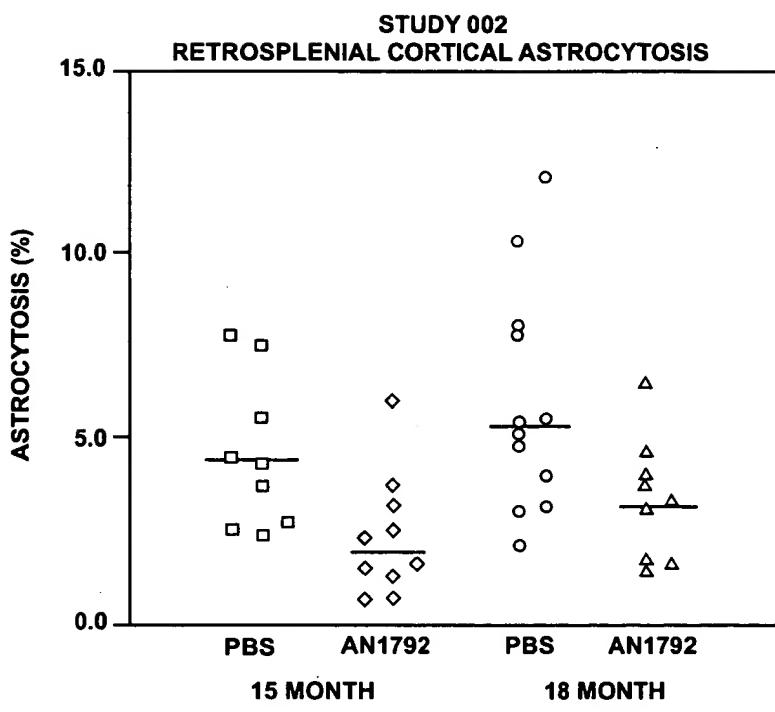

FIG. 9



STUDY 002
RETROSPLENIAL CORTICAL ASTROCYTOSIS

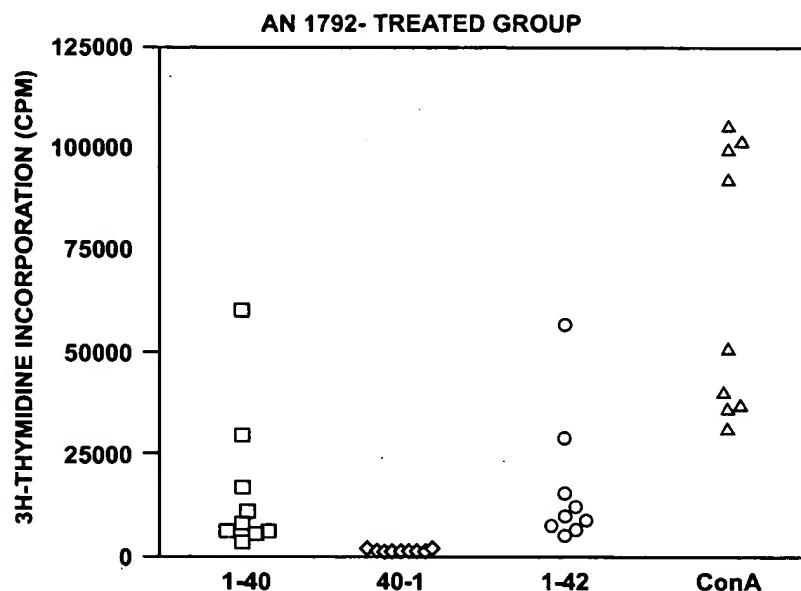

FIG. 10A

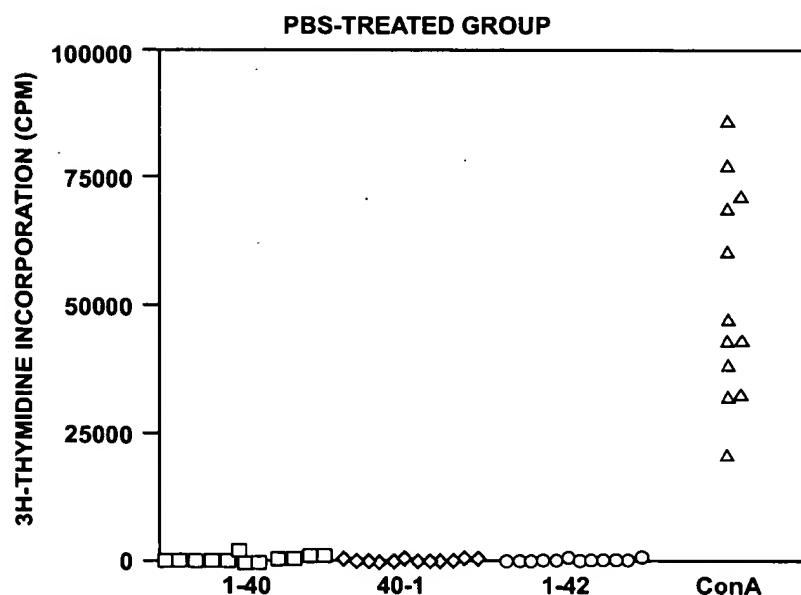

FIG. 10B



Replacement Sheet

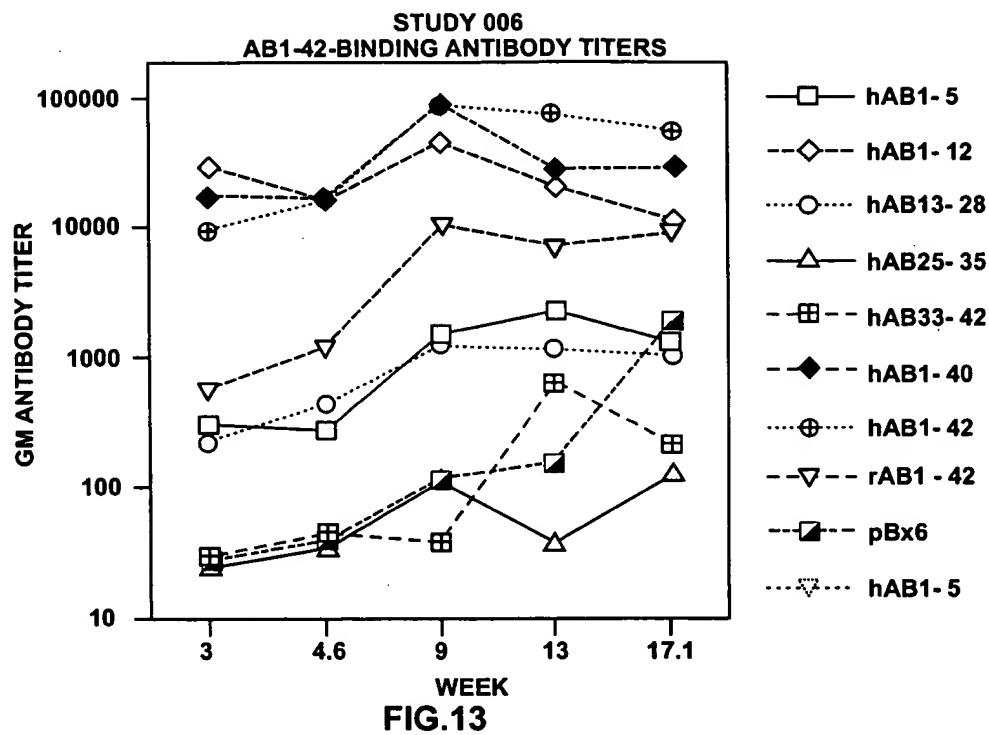

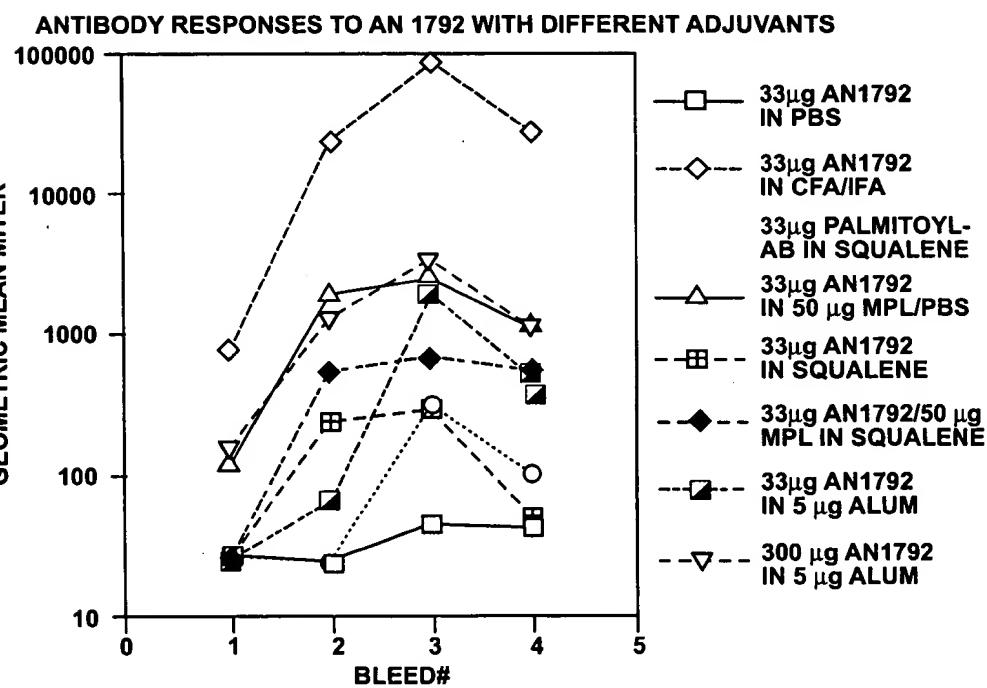

FIG.14

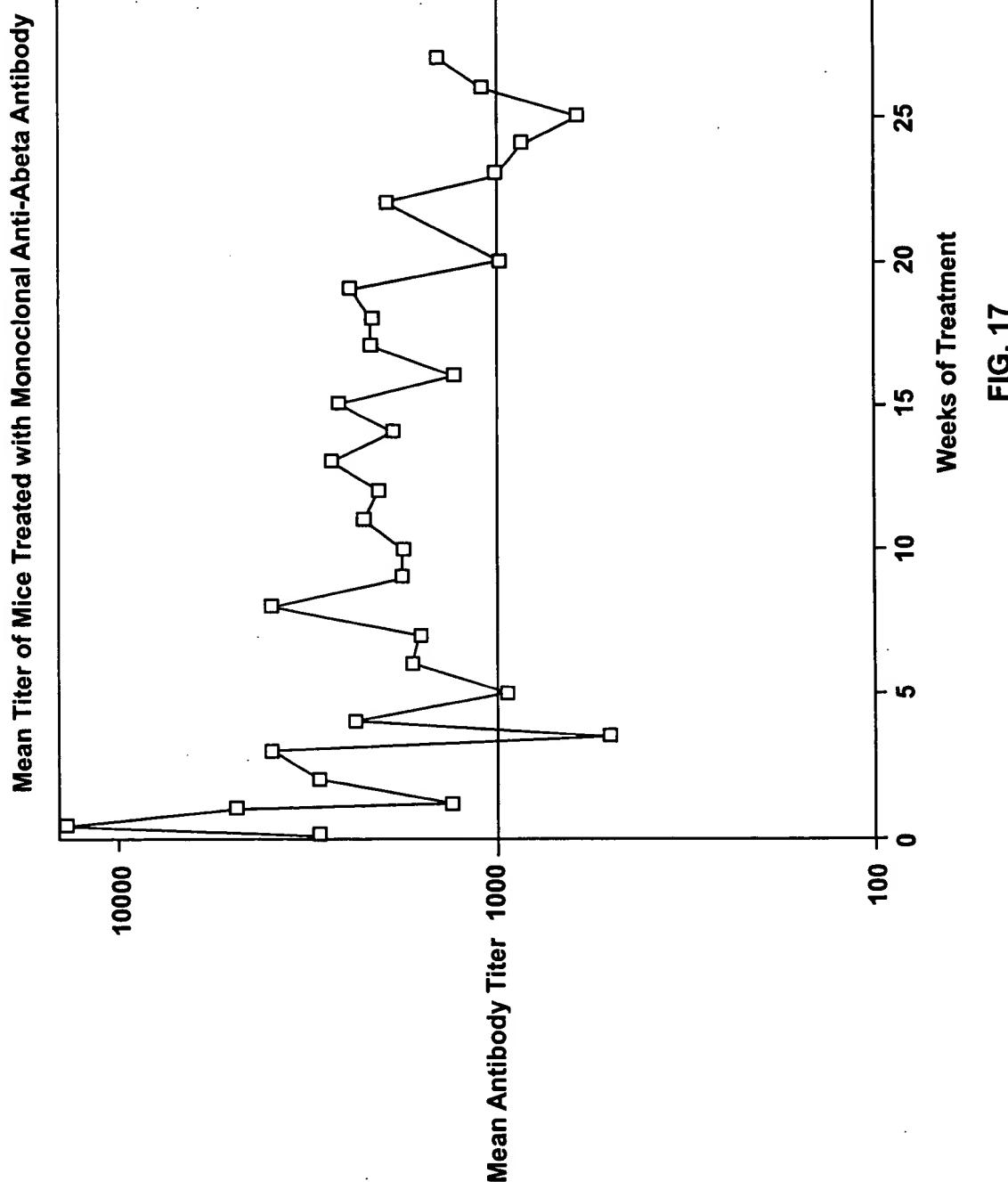

FIG. 17

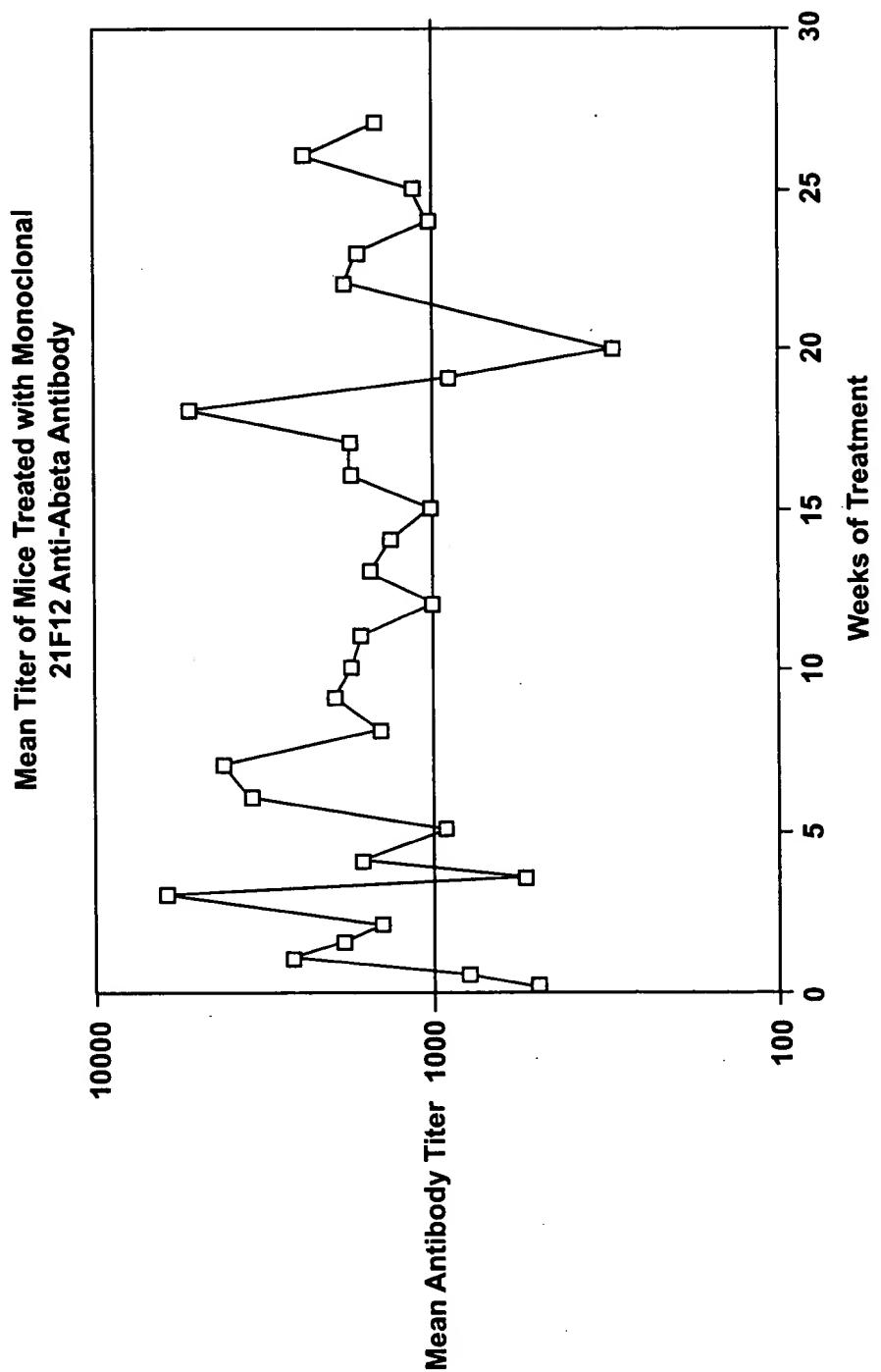

FIG. 18